### My Perfect Lateral Approach

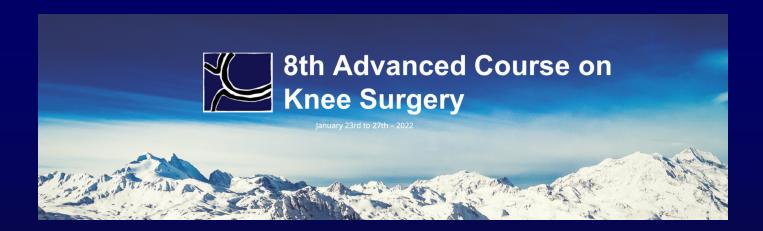

Daniel C. Wascher, M.D.

Department of Orthopaedics
University of New Mexico

#### **Disclosures**

- Fellowship Support
  - Arthrex
- Editorial Board
  - AJSM
  - J of Knee Surgery
- Board of Directors
  - ISAKOS



#### **Associate Editor**



### Thanks for the Invitation





# The Reason I Started Using The Lateral Approach

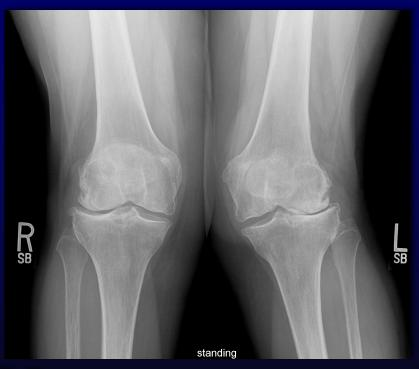

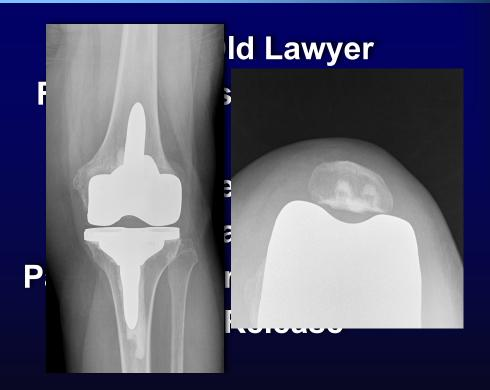



#### **Medial Approach**

#### **Advantages**

- Familiar
- Utilizes Previous Incisions

#### **Disadvantages**

- Difficult to Release IT Band and Lateral Structures
- Visualization of Posterolateral Plateau
- Patellar Tracking



### Follow-up

**6 Months Post-op** 

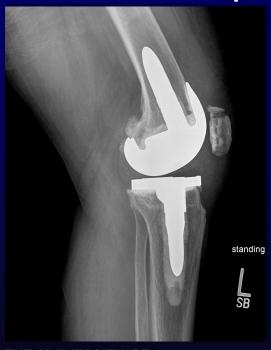

#### 1 Year Post-op

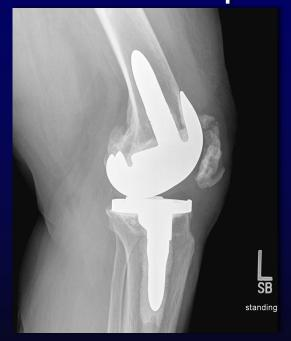



#### **Patellar Osteonecrosis**

#### 2 Year Post-op

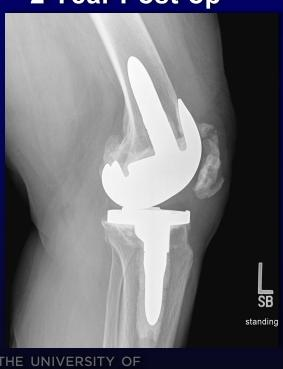

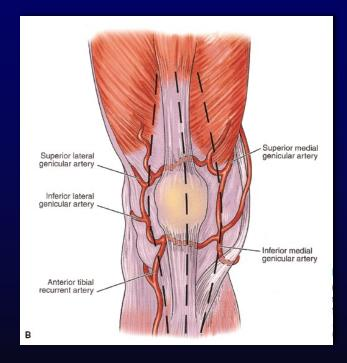

#### What I Learned in Lyon

2015-16 Sabbatical Year in Lyon

Lateral Approach
For Any Amount of Valgus





#### What's Old is New

I Learned an
American Technique
From
French Surgeons

The Lateral Approach to the Valgus Knee

Surgical Technique and Analysis of 53 Cases With Over Two-Year Follow-Up Evaluation

PETER A. KEBLISH, M.D., A.A.O.S.



### Lateral Approach

#### **Advantages**

- Exposure Facilitates Release of Tight Structures
  - ITB
  - Lateral Capsule
  - Popliteus/LCL if needed
- Perfect Patellar Tracking
- Preserves Patellar Blood Supply

#### **Disadvantages**

- Unfamiliar
- Difficultly with Patellar Eversion
- Visualization of Posteromedial Plateau
- Difficulty with Arthrotomy Closure



#### **Skin Incision**

Incision Follows Q Angle
Centered Over
Lateral Aspect of Patella
And
Ending on Lateral
Aspect of Tibial Tubercle

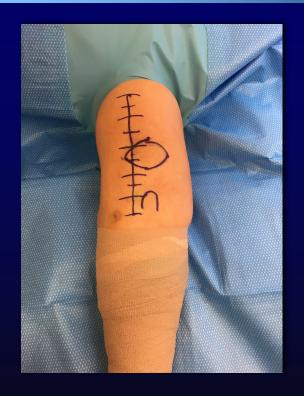



### **Skin Flaps**

Dissect to
Medial Aspect of
Patella
And
To Lateral
Epicondyle

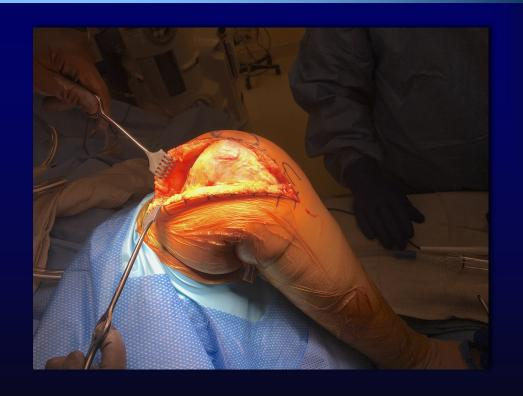



#### **Arthrotomy**

Lateral Aspect of
Patellar Tendon
Medial Border of
Gerdy's Tubercle
2 cm of Anterior
Compartment
Just Through Capsule!!

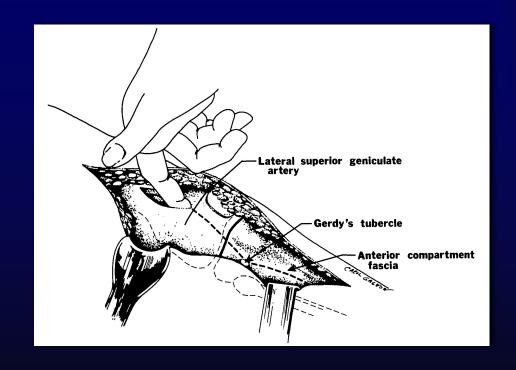



### **Arthrotomy**

#### Reflect Fad Pad With Lateral Capsule

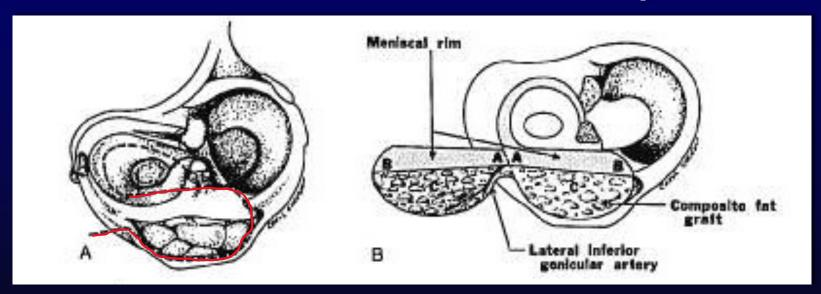



#### Lateral Retinacular Release

If Lateral Retinaculum
Is Extremely Tight,
You Can Perform a
Z-Lengthening

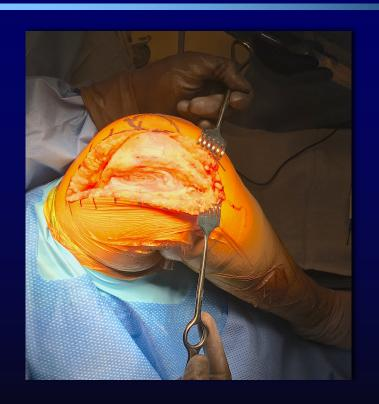



#### **Patellar Eversion**

#### **Occasionally Is Difficult**

- Extend Arthrotomy Proximal
- Reverse Quad Snip
- Tibial Tubercle Osteotomy

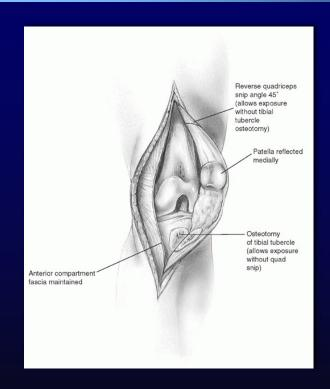



#### **Extension Balancing**

Release IT Band and Anterior compartment As a Sleeve

Release Anterior Lateral Capsule as Needed

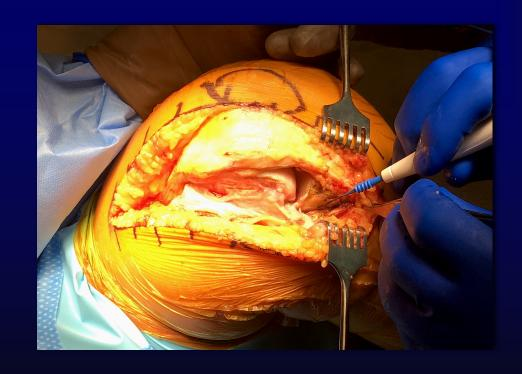



### Final Exposure

**Release Cruciates** 

Place Retractor Adjacent Medial Joint

**Dislocate Tibia** 

**Tibia is Internally Rotated** 

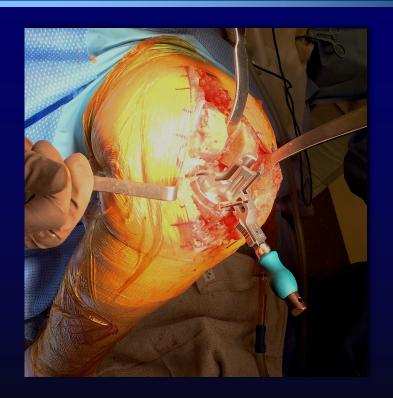



### **Exposure Video**

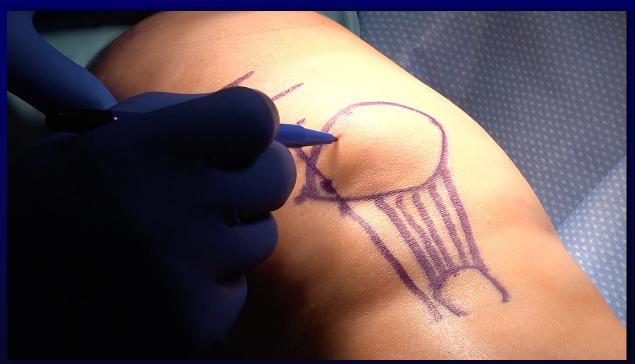



#### **Flexion Balancing**

When Needed
Release Can Be Easily
Performed Off Femur

Epicondylar Osteotomy
Can Also Be
Easily Performed

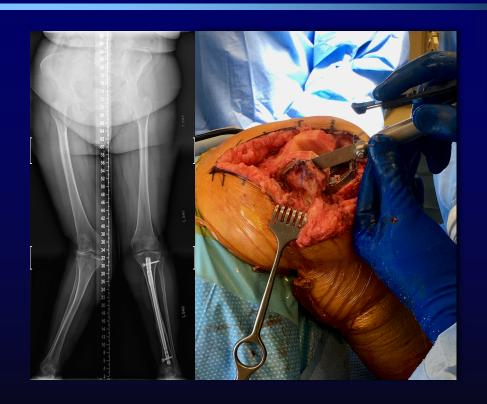



### **Patellar Exposure**

Center Patellar Guide
On Distal Pole of Patella

**Two Pegs Laterally** 

**Lateral Facetectomy** 

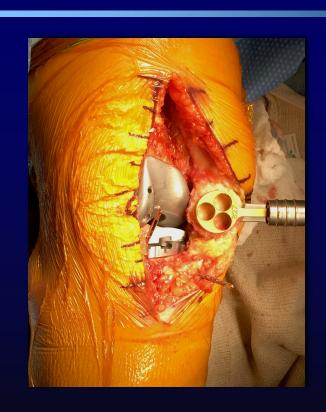



#### Closure

**Interrupted Sutures** 

Incorporate Fat Pad Into Arthrotomy Closure

Drain and/or Incisional Wound Vac

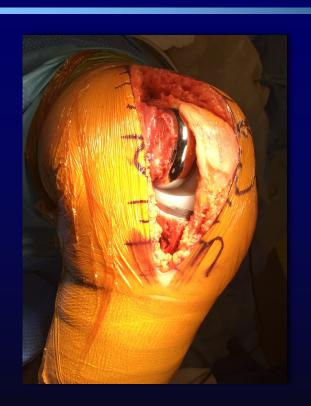



### **Closure Video**

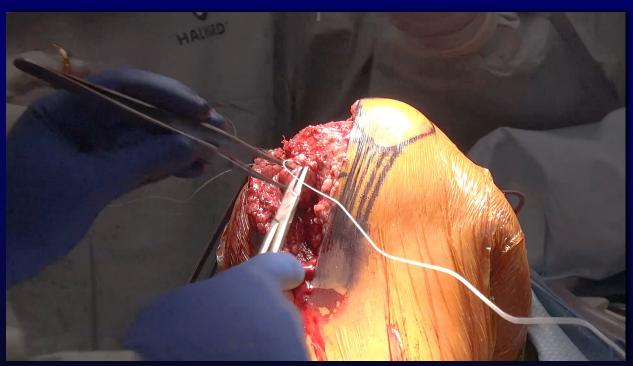



### Lateral Approach

#### **Advantages**

- Exposure Facilitates Release of Tight Structures
  - ITB
  - Lateral Capsule
  - Popliteus/LCL if needed
- Perfect Patellar Tracking
- Preserves Patellar Blood Supply

#### **Disadvantages**

- Unfamiliar
- Difficultly with Patellar Eversion
- Visualization of Posteromedial Plateau
- Difficulty with Arthrotomy Closure



### **Lateral Approach**

A Much Easier
Way to Achieve
A Balanced TKA
In the Valgus
Knee

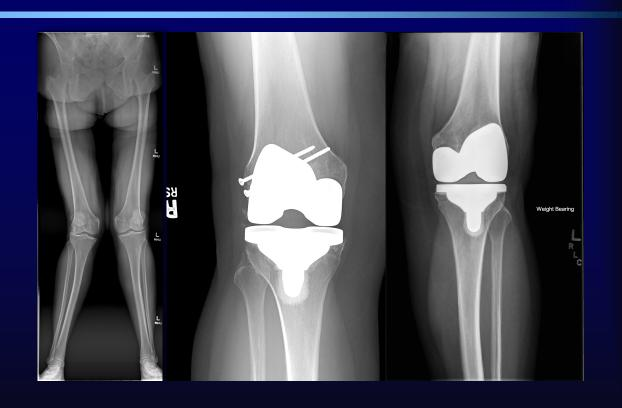



## Thank You!!

